







## Chondrodermatitis Nodularis Helicis

## Pearls

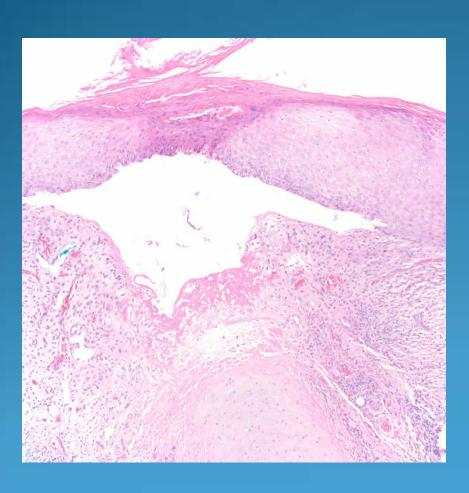

- Recognize ear location with vellus hairs and cartilage
- Variable epidermal changes +/- ulceration
- May have epidermaldermal separation with fibrin
- May have proliferation of perichondrocytes
- Cartilage with eosinophilic degenerative changes